

Laparoscopic gastric bypass with remnant gastrectomy in a super-super obese patient with gastric metaplasia: a surgical hazard?

Francesco Tartamella, Gabriele Petracca, Andrea Romboli, Federico Marchesi

Dipartimento di Medicina e Chirurgia, Sezione di Clinica Chirurgica Generale, Università degli Studi di Parma, Parma, Italia

Summary. The endoscopic inaccessibility of the gastric remnant after Roux-en-Y gastric bypass (RYGBP) for morbid obesity represents an important issue for patients with familiar history of gastric cancer (GC) or affected by premalignant lesions, such as intestinal metaplasia. If a different bariatric procedure is contraindicated, RYGBP with remnant gastrectomy represents a reasonable alternative, significantly reducing the risk of GC but potentially increasing postoperative morbidity. For this reason, only few cases have been reported in the recent Literature and none regarding a super-super obese patient. We present the case of a 55-year-old super-super obese man with a family history of GC and antral gastritis with extensive intestinal metaplasia at preoperative upper endoscopy, who underwent laparoscopic RYGBP with remnant gastrectomy. (www.actabiomedica.it)

Key words: Roux-en-Y gastric bypass, obesity, bariatric surgery, gastric cancer, remnant gastrectomy

Introduction

Laparoscopic Roux-en-Y gastric bypass (RGBP) is a widely adopted bariatric procedure, given its impressive effects on weight loss and comorbidity resolution with a well-demonstrated improvement in quality of life (1-7).

One of the possible concerns about the procedure is endoscopic inaccessibility of the gastric remnant, which can lead to a delayed diagnosis of gastric malignancies.

In Western countries, where gastric cancer (GC) incidence is decreasing and early gastric cancer detection is rare, the above mentioned risk is negligible (8); on the other hand, more attention should be paid to patients with familiar history of GC or affected by premalignant lesions, such as intestinal metaplasia.

While the natural history of intestinal metaplasia is still a matter of debate, there is enough evidence that it may be a risk factor for GC (9, 10).

Many techniques have been proposed to access the gastric remnant, no one of which being ultimately satisfactory for routine endoscopic surveillance (11).

Therefore, any increased risk of GC, which cannot be solved preoperatively, (e.g., helicobacter pylori eradication) can justify the adoption of an alternative bariatric procedure, such as sleeve gastrectomy or, in some specific circumstances, RYGBP with remnant gastrectomy. The remnant removal involves a considerable increase in surgical time and probably more surgical risks, although the few cases reported in the literature do not provide reliable data as to this (12-15).

We present a paradigmatic case of a super-super obese patient with increased neoplastic risk submitted

to Roux-en-Y gastric bypass with remnant gastrectomy.

Case report

A 55 years old male patient, affected by severe morbid obesity (weight: 193 kg, height 1.75 m, BMI: 63 kg/m²) referred to our Institution for a multidisciplinary evaluation for bariatric surgery. Medical history revealed hypertension, type II diabetes mellitus, severe gastro-esophageal reflux disease (GERD) with hiatal hernia and a family history of gastric cancer (father and uncle). No previous abdominal surgery was reported. A preoperative upper endoscopy (UE) showed antral gastritis with extensive intestinal metaplasia (the helicobacter pylori test was negative); a medium size hiatal hernia was confirmed, as well as grade B esophagitis (Los Angeles classification). Echography revealed hepatic steatosis with no biliary tract alteration. Psychiatric evaluation did not find any contraindication for a bariatric procedure, suggesting a restrictive procedure. After a multidisciplinary counseling, we finally indicated a restrictive procedure for the patient. Being aware of the potential worsening of GERD related to sleeve gastrectomy, and particularly worried for the impossibility of endoscopic surveillance of his intestinal metaplasia in case of standard RYGBP, the patient agreed to undergo RYGBP with remnant gastrectomy, aware of the increased operative risk. A standard 6 trocar access was performed (figure 1). Greater gastric curvature was firstly dissected, medially to laterally, and the fundus completely mobilized, dividing the short gastric vessels. Right gastroepiploic and right gastric vessels were divided close to the gastric wall, and the duodenum was then divided using a 60 mm endoscopic linear stapler. Gastric resection was completed stapling the stomach on a 37-French calibration tube, creating a gastric pouch of 40 cc. An antecolic antegastric RYGBP was finally performed (figure 2). The remnant was extracted by an enlargement of a midline trocar and two drains were left in place. Because of the important omental adhesions and impressive visceral adiposity, the intervention was technically demanding (287 min). Postoperative course required a 3 days ventilation sup-

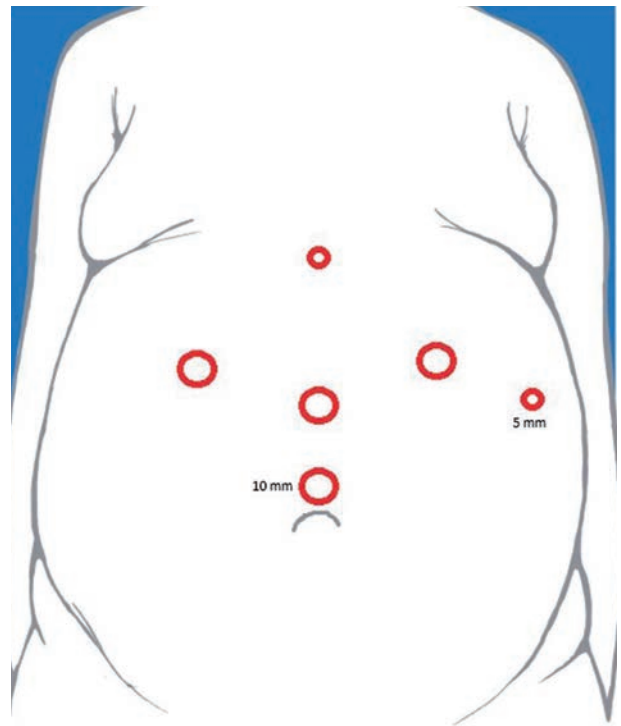

Figure 1. Trocar position

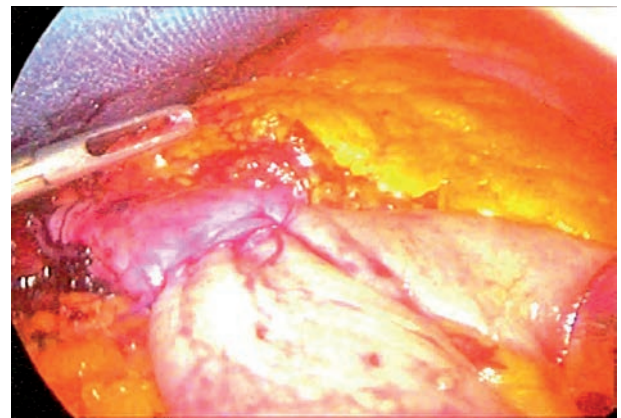

Figure 2. The gastro-jejunal anastomosis

port in Intensive Care Unit, and was otherwise surgically regular. The patient was discharged on the 8th postoperative day. At 6-month follow-up the patient presented an excess weight loss of 43%, diabetes and hypertension were resolved and he did not complain of any GERD symptom.

Discussion

In spite of its declining incidence in the last decades, GC still represents the second leading cause of cancer-related death in the world (16, 17), due to poor prognosis (18, 19). Obesity is considered a risk factor for some types of GC (20); bariatric surgery could represent a preventive measure in this sense, but relative risk reduction is difficult to assess, owing to the lack of cross sectional or case control studies.

Despite the few cases of GC after RYGBP reported in the literature (8), many concerns have been raised regarding possible delay in diagnosis due to the endoscopic inaccessibility of the remnant.

In fact, functional activity suppression, along with reduced contact with alimentary carcinogenic agents, seems to represent a protective factor against GC after RYGB (21); therefore, the lack of endoscopic surveillance should not be considered an issue, especially in low incidence countries.

On the other hand, in case of premalignant lesions or familiarity for GC, the indication for RYGBP should be carefully considered.

Indeed, as demonstrated by Correa, intestinal type gastric cancer frequently develops through a sequence of histological events: chronic gastritis, intestinal metaplasia, dysplasia, and finally invasive carcinoma (22). In particular, intestinal metaplasia may increase the risk of gastric cancer proportionally to its extension (10). Although recently debated, UE with bioptic mapping is therefore considered a mandatory investigation practice prior to RYGBP (23, 24).

In case of intestinal metaplasia detection at preoperative UE, endoscopic surveillance of gastric remnant surely represents an important issue. Many techniques to endoscopically access the remnant have been described, mainly if biliary tract maneuvers are required. All the above techniques require a minimally invasive surgical approach to the remnant, and cannot be proposed for endoscopic routine surveillance.

Some authors proposed a RYGBP on vertical banded gastroplasty in order to endoscopically access the remnant (25). The above technique seems to be useful in providing an endoscopic direct access (oral) to biliary tract in the not infrequent cases of postoperative lithiasis, even though gallbladder removal is of-

ten performed during RYGBP. On the other hand, in Western countries, where detection of early GC during routine endoscopic surveillance is extremely rare, its role as a primary prevention for GC is doubtful.

“Serological biopsy” (Gastropanel) for surveillance of gastric remnant, as recently reported (21), cannot be considered a reliable measure too.

In case of high risk patients, a RYGBP with remnant gastrectomy is otherwise a really effective measure to prevent GC, removing the greater part of the stomach along with its “instable” mucosa.

The real impact on surgical risk of adding a remnant gastrectomy is difficult to evaluate, because of the few reports in the Literature (12-15). In experienced surgical units, remnant removal should not be considered a demanding procedure, even though visceral obesity could represent a technical issue, as already demonstrated in various fields of laparoscopic surgery (26-28). Moreover, duodenal stump leaks represent an additional surgical risk and prolonged surgical times could lead to postoperative respiratory complications, particularly in super-super obese patients.

Sleeve gastrectomy certainly represents the most reasonable alternative to RYGBP for obese patients with premalignant gastric lesions. However, the reported worsening of symptoms represents at least a relative contraindication in patients affected by GERD (29).

In those rare cases, if a malabsorptive procedure is contraindicated based on preoperative evaluations, as for the case we are presenting, RYGBP with remnant removal remains the most reasonable option.

Conclusions

RYGBP with remnant gastrectomy represents an alternative to standard RYGBP in obese patients that are candidates for a restrictive procedure with increased risk of GC. Due to a potential surgical risk increase, it should be taken into consideration only if an alternative procedure (e.g. sleeve gastrectomy) is contraindicated.

All procedures performed in studies involving human participants were in accordance with the ethical standards of the institutional and/or national research committee and with the 1964 Helsinki declaration and its later amendments or comparable ethical standards.

References

- Buchwald H, Oien D. Metabolic/bariatric surgery worldwide 2011. *Obes Surg* 2013; 23(4): 427-36.
- Torquati A, Lutfi RE, Richards WO. Predictors of early quality-of-life improvement after laparoscopic gastric bypass surgery. *Am J Surg* 2007; 193: 471-475.
- Marchesi F, De Sario G, Reggiani V, Tartamella F, Giamaresi A, Cecchini S, et al. Road running after gastric bypass for morbid obesity: rationale and results of a new protocol. *Obes Surg* 2015; 25(7): 1162-70.
- Marchesi F, Giacosa R, Reggiani V, De Sario G, Tartamella F, Melani E, Mita MT, Cinieri FG, Cecchini S, Riccò M, Salcuni P, Roncoroni L. Morphological Changes in the Carotid Artery Intima after Gastric Bypass for Morbid Obesity. *Obes Surg* 2017 Feb; 27(2): 357-363.
- Grieco MP, Bertozzi N, Simonacci F, et al. Quality of life in post-bariatric surgery patients undergoing aesthetic abdomi-noplasty: Our experience. *Surg Chrn* 2016; 21: 5-8.
- Riccò M, Marchesi F, Tartamella F, Rapacchi C, Pattonieri V, Odone A, Forlini C, Roncoroni L, Signorelli C. The impact of bariatric surgery on health outcomes, wellbeing and employment rates: analysis from a prospective cohort study. *Ann Ig* 2017 Sep-Oct; 29(5): 440-452.
- De Panfilis C, Generali I, Dall'Aglio E, Marchesi F, Osola P, Marchesi C. Temperament and one-year outcome of gastric bypass for severe obesity. *Surg Obes Relat Dis* 2014 Jan-Feb; 10(1): 144-8.
- Orlando G, Pilone V, Vitiello A, Gervasi R, Lerose MA, Silecchia G, Puzziello A. Gastric cancer following bariatric surgery: a review. *Surg Laparosc Endosc Percutan Tech* 2014 Oct; 24(5): 400-5.
- Park YH, Kim N. Review of atrophic gastritis and intestinal metaplasia as a premalignant lesion of gastric cancer. *J Cancer Prev* 2015 Mar; 20(1): 25-40. doi:10.15430/JCP.2015.20.1.25. Review.
- Sugimura T, Matsukura N, Sato S. Intestinal metaplasia of the stomach as a precancerous stage. *IARC Sci Publ* 1982: 515-30.
- Martinez J, Guerrero L, Byers P, Lopez P, Scagnelli T, Azuaje R, Dunkin B. Endoscopic retrograde cholangiopancreatography and gastroduodenoscopy after Roux-en-Y gastric bypass. *Surg Endosc* 2006 Oct; 20(10): 1548-50.
- Voellinger DC, Inabnet WB. Laparoscopic Roux-en-Y gastric bypass with remnant gastrectomy for focal intestinal metaplasia of the gastric antrum. *Obes Surg* 2002 Oct; 12(5): 695-8.
- Madan AK, Lanier BJ, Tichansky DS, Ternovits CA. Laparoscopic Roux-en-Y gastric bypass with subtotal gastrectomy. *Obes Surg* 2005 Oct; 15(9): 1332-5.
- Sodji M, Sebag FA, Catheline JM. Laparoscopic gastric bypass with subtotal gastrectomy for a super-obese patient with Biermer anemia. *Obes Surg* 2007 Aug; 17(8): 1132-5.
- Leuratti L, Alfa-Wali M, Bonanomi G. Intraoperative findings during a gastric bypass necessitating the removal of the gastric remnant. to proceed or not with the elective plan? *Surg Obes Relat Dis* 2013 Sep-Oct; 9(5): 69-71.
- Guggenheim DE, Shah MA. Gastric cancer epidemiology and risk factors. *J Surg Oncol* 2013; 107: 230-6.
- Mita MT, Marchesi F, Cecchini S, Tartamella F, Riccò M, Abongwa HK, Roncoroni L. Prognostic assessment of gastric cancer: retrospective analysis of two decades. *Acta Biomed* 2016 Sep 13; 87(2): 205-11.
- Roukos DH. Current status and future perspectives in gastric cancer management. *Cancer Treat Rev* 2000 Aug; 26(4): 243-55.
- Marchesi F, Mita MT, Cecchini S, Ziccarelli A, Michieletti E, Del Rio P, Roncoroni L. Obstructive jaundice by lymph node recurrence of gastric cancer: can surgical derivation still play a role? *Hepatogastroenterology* 2014 Nov-Dec; 61(136): 2443-7.
- Zakaria D, Shaw A. Cancers attributable to excess body weight in Canada in 2010. *Health Promot Chronic Dis Prev Can* 2017 Jul; 37(7): 205-214.
- Marchesi F, Tartamella F, De Sario G, Forlini C, Caleffi A, Riccò M, Di Mario F. The Sleeping Remnant. Effect of Roux-En-Y Gastric Bypass on Plasma Levels of Gastric Biomarkers in Morbidly Obese Women: A Prospective Longitudinal Study. *Obes Surg* 2017 Jul; 27(7): 1901-1905.
- Correa P. A human model of gastric carcinogenesis. *Cancer Res* 1988; 48: 3554-60.
- Zeni TM, Frantzides CT, Mahr C, Denham EW, Meiselman M, Goldberg MJ, Spiess S, Brand RE. Value of preoperative upper endoscopy in patients undergoing laparoscopic gastric bypass. *Obes Surg* 2006 Feb; 16(2): 142-6.
- Schigt A, Coblijn U, Lagarde S, Kuiken S, Scholten P, van Wagenveld B. Is esophagogastroduodenoscopy before Roux-en-Y gastric bypass or sleeve gastrectomy mandatory? *Surg Obes Relat Dis* 2014 May-Jun; 10(3): 411-7; quiz 565-6
- Cariani S, Palandri P, Della Valle E, Della Valle A, Di Cosmo L, Vassallo C, Caminiti A, Amenta E. Italian multicenter experience of Roux-en-Y gastric bypass on vertical banded gastroplasty: four-year results of effective and safe innovative procedure enabling traditional endoscopic and radiographic study of bypassed stomach and biliary tract. *Surg Obes Relat Dis* 2008 Jan-Feb; 4(1): 16-25.
- Sarli L, Rollo A, Cecchini S, Regina G, Sansebastiano G, Marchesi F, Veronesi L, Ferro M, Roncoroni L. Impact of obesity on laparoscopic-assisted left colectomy in different stages of the learning curve. *Surg Laparosc Endosc Percutan Tech* 2009 Apr; 19(2): 114-7.
- Marchesi F, Pinna F, Cecchini S, Sarli L, Roncoroni L. Prospective comparison of laparoscopic incisional ventral hernia repair and Chevrel technique. *Surg Laparosc Endosc Percutan Tech* 2011 Oct; 21(5): 306-10.
- Cecchini S, Cavazzini E, Marchesi F, Sarli L, Roncoroni L. Computed tomography volumetric fat parameters versus body mass index for predicting short-term outcomes of colon surgery. *World J Surg* 2011 Feb; 35(2): 415-23.

29. Marchesi F, Pinna F, Percalli L, Cecchini S, Riccò M, Costi R, Pattonieri V, Roncoroni L. Totally laparoscopic right colectomy: theoretical and practical advantages over the laparo-assisted approach. *J Laparoendosc Adv Surg Tech A* 2013 May; 23(5): 418-24.
30. Felsenreich DM, Kefurt R, Schermann M, Beckerhinn P, Kristo I, Krebs M, Prager G, Langer FB. Reflux, Sleeve Dilation, and Barrett's Esophagus after Laparoscopic Sleeve Gastrectomy: Long-Term Follow-Up. *Obes Surg* 2017 Jun 8.

Received: 3 August 2017

Accepted: 11 September 2017

Correspondence:

Federico Marchesi

Università degli Studi di Parma - Dipartimento di Medicina e Chirurgia - Sezione di Clinica Chirurgica Generale
Via Gramsci, 14 - 43100 Parma

Tel. +39 0521 702156 - Fax +39 0521 940125

E-mail: fede53@lycos.com