Letter to the editor

## © Mattioli 1885

## Is there any indication to isolate children with endobronchial tuberculosis due to erosion of a lymph node inside the bronchus after diagnostic bronchial biopsies?

Antonino Capizzi, Oliviero Sacco, Michela Silvestri, Giovanni A. Rossi Department of Pediatrics, Pulmonary and Allergy Disease Unit and Cystic Fibrosis Center, Istituto Giannina Gaslini, Genoa, Italy

In developed countries, tuberculosis (TB) in children is a relatively uncommon disease (1). However, in recent years the risk of infection is progressively increased, due to refugees and immigrants coming from "at risk countries", where drug-resistant mycobacteria are prevalent (1). Children are usually evaluated for TB for the presence of symptoms or signs suggestive of disease or because of closed contact with patients with active disease (2). However, the diversity of the clinical presentation and the nonspecific nature of most symptoms often complicate the diagnosis. This is especially true for the primary infection, in which clinical signs are often subtle. When airway involvement occurs, the usual presenting symptom is a persistent, non-remitting cough with or without wheeze, unresponsive to treatment (2,3). When enlarged infected lymph nodes compress the airway, they cause either partial obstruction with a ball-valve effect, leading to lung hyperinflation, or a complete obstruction, with lobar collapse (3). Unilateral obstructive emphysema seen on chest X-ray in a pediatric patient may be related to a variety of conditions including aspirated foreign bodies, granulomas, neoplasms or extrinsic compression by mediastinal adenopathies (4). In the presence of a symptomatic,

Largo G. Gaslini, 5 16147, Genoa, Italy

E-mail: giovannirossi@gaslini.org

progressive airway obstruction, not related to an aspirated foreign body, there is the need for a quick histological diagnosis (5). When airway compression by tuberculous adenopathies leads to endobronchial tuberculosis, the histological evaluation of bronchial biopsies shows the typical epithelioid cell granulomas with necrosis but also the presence of acid-fast bacilli (6). Whether bronchial biopsies induce the release of bacilli in the airways and, therefore, resulting in the need to isolate the patient is not known.

We report the case of a 3-year-old Caucasian girl, that was admitted with a 3 months-history of progressively worsening cough and wheezing, only partially responsive to treatment with inhaled b<sub>2</sub>-agonists and inhaled and, occasionally, systemic corticosteroids. She had a mild dyspnea: her SaO<sub>2</sub> was 95% in room air and a respiratory rates of 39 breaths/min. Breath sounds were almost absent over middle-lower portion of the right hemithorax and a chest X-ray showed marked hyperinflation of right lung in the middle-lower fields, with controlateral shift of the mediastinum (figure 1A). Fiberoptic endoscopy was performed with a 4 mm distal-end diameter video bronchoscope (Olympus BF-P180, Olympus Corp of America, New Hyde Park, NY, U.S.A.) (7). Subtotal occlusion of the bronchus intermedius was seen by a lobulated tumor mass, with a wide plant base, leading to a ball-valve phenomenon on expiration (figure 1B). No ulcerations of the mucosa covering mass were detected. Multiple bronchial biopsies were obtained through the 2 mm diameter working channel of the fiberoptic bronchoscope (insert in figure 1B): the histopathological examination demonstrat-

Received: 9 November 2016

Accepted after revision: 9 November 2016

Correspondence: Giovanni A. Rossi, MD

Pediatric Pulmonary and Allergy Disease Unit, Cystic Fibrosis Center, Istituto Giannina Gaslini,

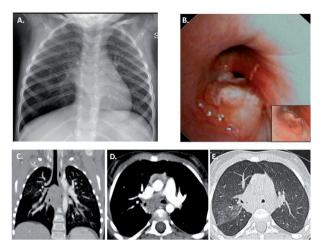

**Fig. 1.** A). Chest X-ray at admission showing marked hyperinflation of right lung in the middle-lower fields, with controlateral shift of the mediastinum. B). Endoscopic view of the lobulated tumor mass occluding the bronchus intermedius before and, in the insert, after multiple bronchial biopsies. C and D). Contrastenhanced CT scan of the thorax performed after bronchial bopsy: coronal and axial views of the mediastinal window. E). Axial view of one section of the same CT scan, lung window

ed the presence of a granulomatous inflammation with caseation necrosis, lymphocytes and multinucleated giant cells, surrounded by epithelioid cells aggregates. The presence of few histiocytes containing acid-fast bacilli was demonstrated by Ziehl-Neelsen stain. Smear for acid-fast bacilli, culture and polymerase chain reaction for mycobacteria were negative on bronchial washing and aspirate performed after bronchial biopsies. Contrast-enhanced CT scan of the thorax, performed after bronchoscopy, demonstrated mediastinal lymphadenopathies, compressing the right main stem bronchus and obstructing the bronchus intermedius (figures 1C and D). Ground glass opacities were present in the posterior segment of the right upper lobe (figure 1E). The purified protein derivative skin test was positive and a three drug treatment (rifampicin, isoniazid and pyrazinamide) was prescribed. No evidence of TB infection was identified in the family or in close associates and the follow up visits in the following months, demonstrated an excellent clinical response to the treatment.

Endobronchial infections caused by *Mycobacterium tuberculosis* recognizes five potential mechanisms: (I) direct invasion from an adjacent parenchymal focus; (II) implantation of the organisms from infected sputum; (III) haematogenous spread; (IV) lymphatic drainage from the parenchyma towards the peribron-

chial region; (V) erosion of a lymph node inside a bronchus; (4-7). This last presentation, that is generally not associated with the presence acid-fast bacillus in sputum (8), is usually a complication of a primary infection caused by encroachment and fixation of enlarged lymph nodes to the bronchi (9). In the early stages the enlarged lymph nodes compress the bronchial wall reducing the airway lumen. The infection and the host inflammatory reaction may then progresses through the walls of the bronchi forming a submucosal tubercle that looks like a polypoid mass, as in our patient. Ulceration of the granulation tissue may occur, with extrusion of the caseous material in the airways which may contain live mycobacteria (3,9). However, the negative microbiological tests on bronchial aspirate suggest that the possibility that the diagnostic maneuvers had been made our child infectious was extremely unlikely. As compared to the subsequent ages, pediatric patients are considered to be relatively non-contagious because they often have paucibacillary disease, produce a less forceful cough and show low incidence of cavitary lesions, condition thought to be associated with respiratory spreading of infection (10-12).

Indeed, the presence of few histiocytes containing acid-fast bacilli, demonstrated in our patient, is a characteristic of lymph node involvement in primary TB (13). Although anecdotal reports of TB transmission of involving young infants without cavitary lesions are available (15-17), three reports from the United States demonstrated a complete lack of transmission from children with pulmonary TB to healthcare workers despite the occurrence of uncontrolled exposure (18-20). In general, when patients are at risk of spreading the infection but do not require hospitalization for other reasons, respiratory isolation can be implemented at home provided that there is sufficient family/social support and there are no risks for household members or the community at large (21).

## References

- World Health Organization. Global Tuberculosis Report 2016. Document WHO/HTM/TB/2016.08. Geneva: World Health Organization; 2016.
- Perez-Velez CM, Marais BJ. Tuberculosis in children. N Engl J Med 2012; 367(4): 348-61.
- Wood GS, Gonzalez C, Done S, Albus RA. Endobronchial tuberculosis in children. A case report and review. Int J Pediatr Otorhinolaryngol 1990; 20(3): 241-5.

- Midulla F, de Blic J, Barbato A, Bush A, Eber E, Kotecha S, Haxby E et al. ERS Task Force. Flexible endoscopy of paediatric airways. Eur Respir J 2003; 22(4): 698-708.
- de Blic J, Azevedo I, Burren CP, Le Bourgeois M, Lallemand D, Scheinmann P. The value of flexible bronchoscopy in childhood pulmonary tuberculosis. Chest 1991; 100(3): 688-92.
- Danila E, Zurauskas E. Diagnostic value of epithelioid cell granulomas in bronchoscopic biopsies. Intern Med 2008; 47(24): 2121-6.
- Ghezzi M, Silvestri M, Sacco O, Panigada S, Girosi D, Magnano GM, Rossi GA. Mild tracheal compression by aberrant innominate artery and chronic dry cough in children. Pediatr Pulmonol 2016; 51(3): 286-94.
- Sahin F, Yıldız P. Characteristics of endobronchial tuberculosis patients with negative sputum acid-fast bacillus. J Thorac Dis 2013; 5(6): 764-70.
- Kashyap S, Mohapatra PR, Saini V. Endobronchial tuberculosis. Indian J Chest Dis Allied Sci 2003; 45(4): 247-56.
- Wong KS, Huang YC, Lai SH, Chiu CY, Huang YH, Lin TY. Validity of symptoms and radiographic features in predicting positive AFB smears in adolescents with tuberculosis. Int J Tuberc Lung Dis 2010; 14(2): 155-9.
- Piccini P, Chiappini E, Tortoli E, de Martino M, Galli L. Clinical peculiarities of tuberculosis. BMC Infect Dis 2014; 14 Suppl 1: S4.
- 12. Lo Vecchio A, Bocchino M, Lancella L, Gabiano C, Garazzino S, Scotto R, et al. Indications to Hospital Admission and Isolation of Children With Possible or Defined Tuberculosis: Systematic Review and Proposed Recommendations for Pediatric Patients Living in Developed Countries. Medicine (Baltimore) 2016 Feb; 95(5): 1.
- Ioachim's Lymph Node Pathology, fourth edition. Ioachim HL and Medeiros LJ Eds. Lippincot Williams & Wilkins, Phyladelphia, PA. 2009: 141-2.

- Crockett M, King SM, Kitai I, Jamieson F, Richardson S, Malloy P, Yaffe B, et al. Nosocomial transmission of congenital tuberculosis in a neonatal intensive care unit. Clin Infect Dis 2004; 39(11): 1719-23.
- Mouchet F, Hansen V, Van Herreweghe I, Vandenberg O, Van Hesse R, Gérard M, Toppet M, et al. Tuberculosis in a healthcare workers caring for a congenitally infected infant. Infect Control Hosp Epidemiol 2004; 25(12): 1062-6.
- Rabalais G, Adams G, Stover B. PPD skin test conversion in healthcare workers after exposure to Mycobacterium tuberculosis infection in infants. Lancet 1991; 338(8770): 826.
- Reynolds DL, Gillis F, Kitai I, Deamond SL, Silverman M, King SM, et al. Transmission of Mycobacterium tuberculosis from an infant. Int J Tuberc Lung Dis 2006; 10(9): 1051-6.
- Christie CD, Constantinou P, Marx ML, Willke MJ, Marot K, Mendez FL, et al. Low risk for tuberculosis in a regional pediatric hospital: nine-year study of community rates and the mandatory employee tuberculin skin-test program. Infect Control Hosp Epidemiol 1998; 19(3): 168-74.
- Muñoz FM, Ong LT, Seavy D, Medina D, Correa A, Starke JR. Tuberculosis among adult visitors of children with suspected tuberculosis and employees at a children's hospital. Infect Control Hosp Epidemiol 2002; 23(10): 568-72.
- Cruz AT, Medina D, Whaley EM, Ware KM, Koy TH, Starke JR. Tuberculosis among families of children with suspected tuberculosis and employees at a children's hospital. Infect Control Hosp Epidemiol 2011; 32: 188-90.
- Centers for Disease Control and Prevention (CDC). TB elimination. Respiratory Protection in Health-care Settings. 2015; www.cdc.gov/ tb. (last accessed October 25, 2016).